

FIGURE 2

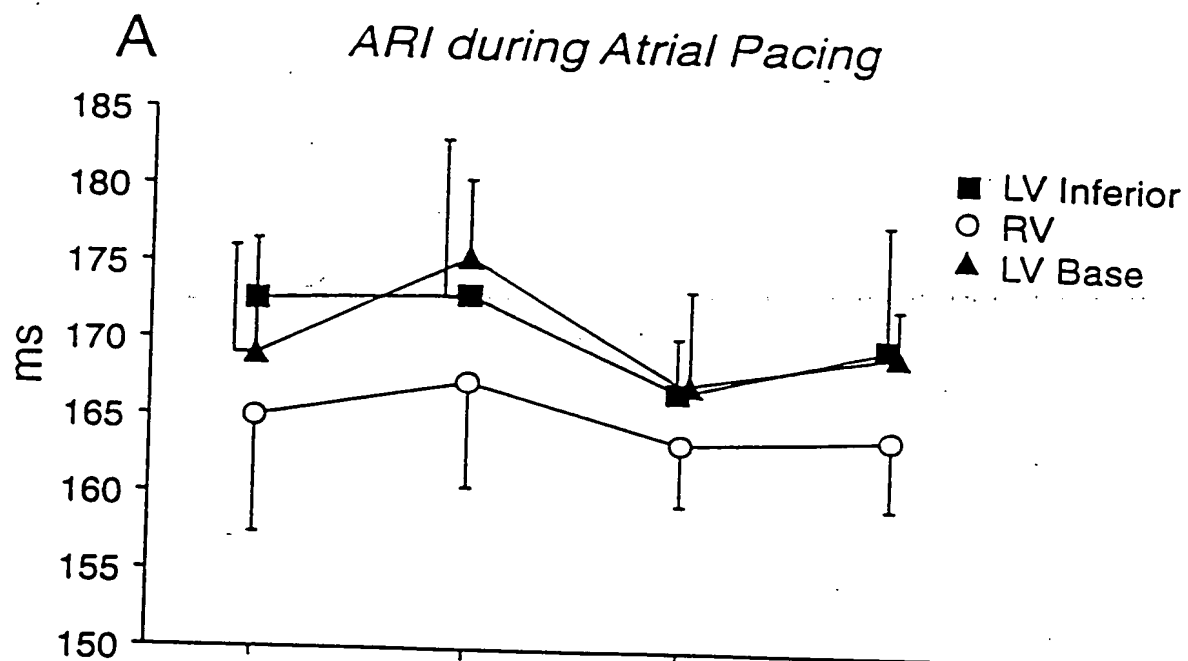

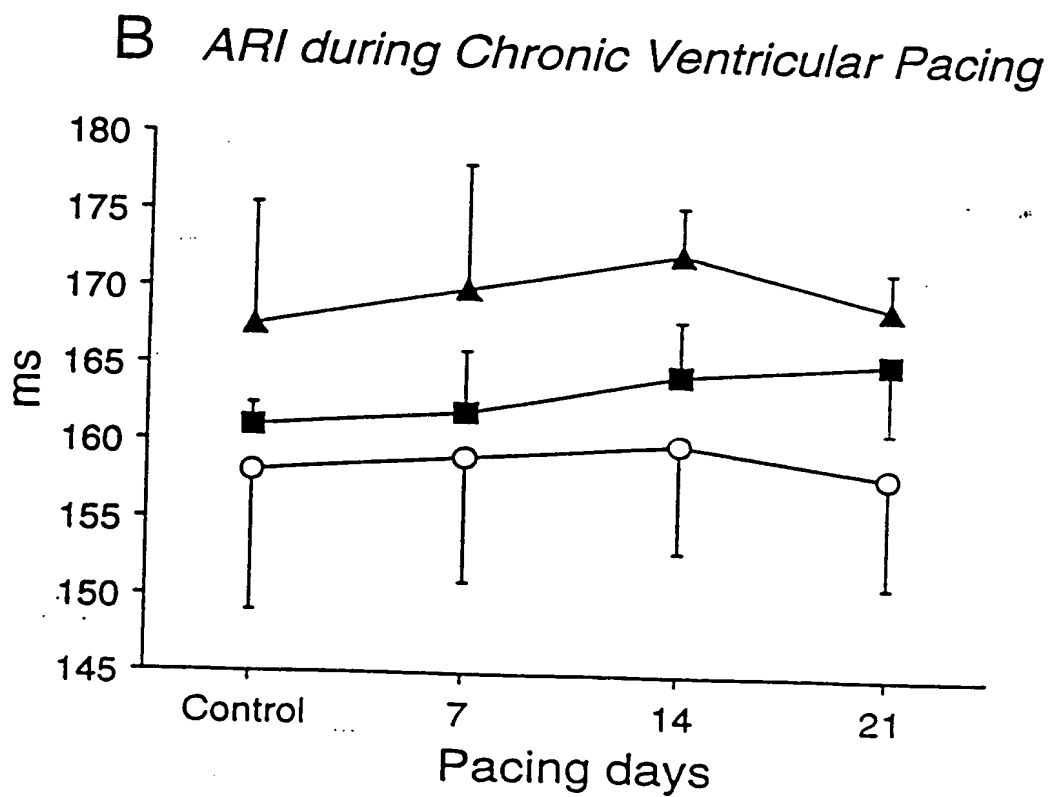

FIGURE 3



25 μm

FIGURE 4

FIGURE 5



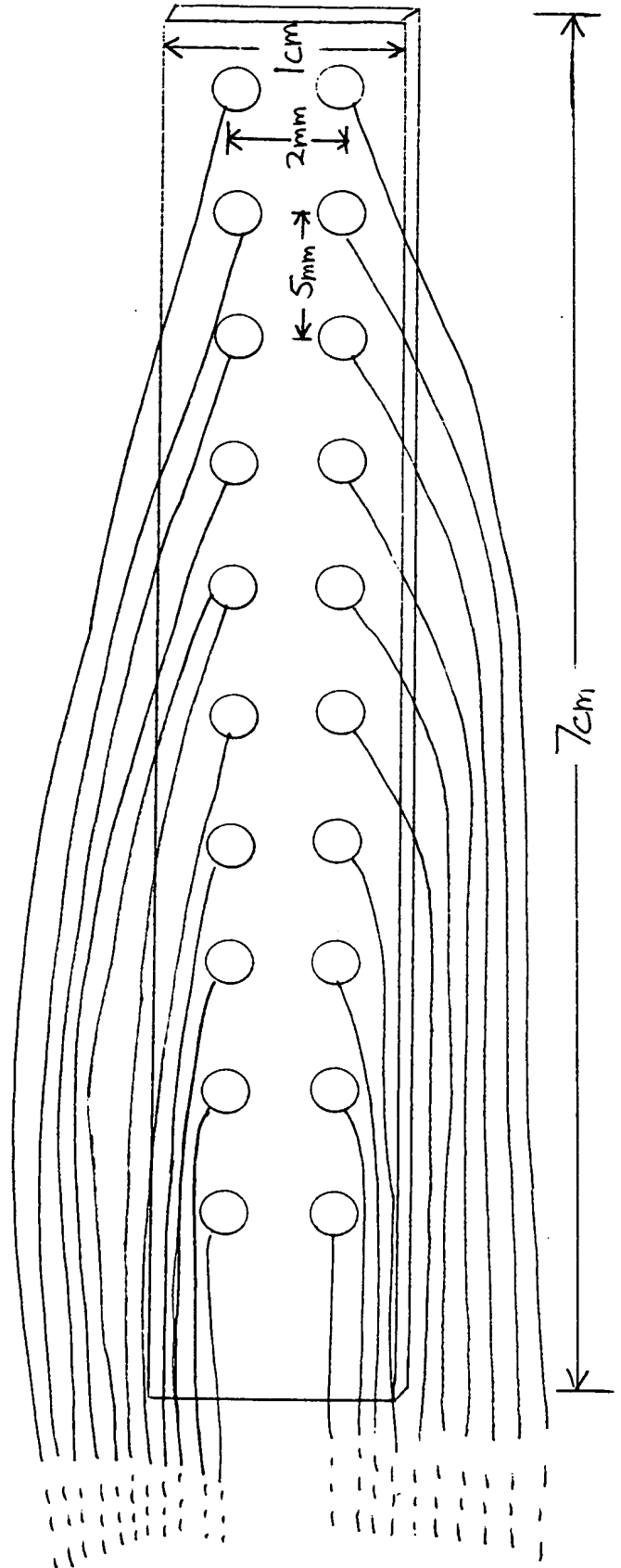

Pacing-Induced T Wave Changes On ECG in the Canine Heart



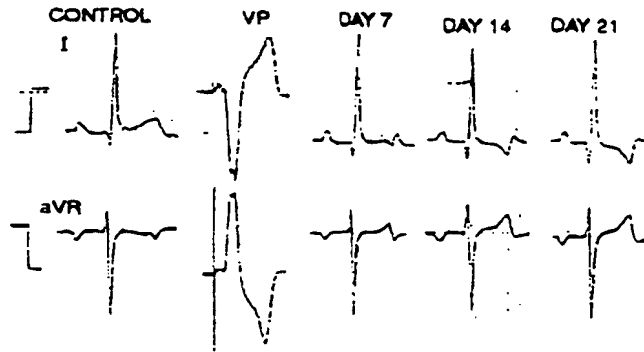

Pacing-Induced T Wave Changes On VCG in the Canine Heart

Frontal Plane

- A. Sinus rhythm - Control
- D. Sinus rhythm - Memory



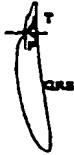

- B. Ventricular pacing



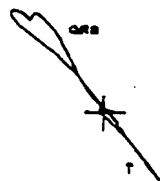

- C. T wave progression



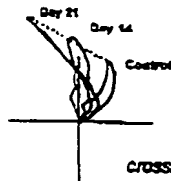

crosshair size = 0.5 x 0.5 mV

FIGURE 6

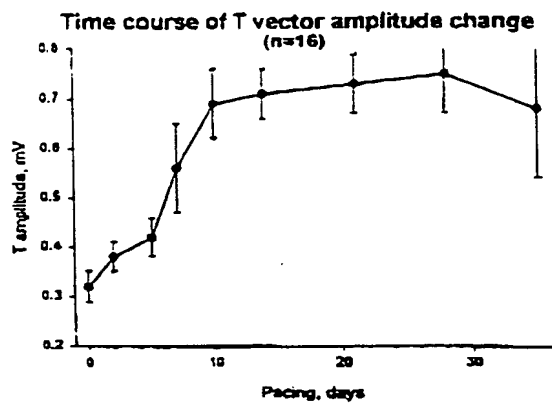

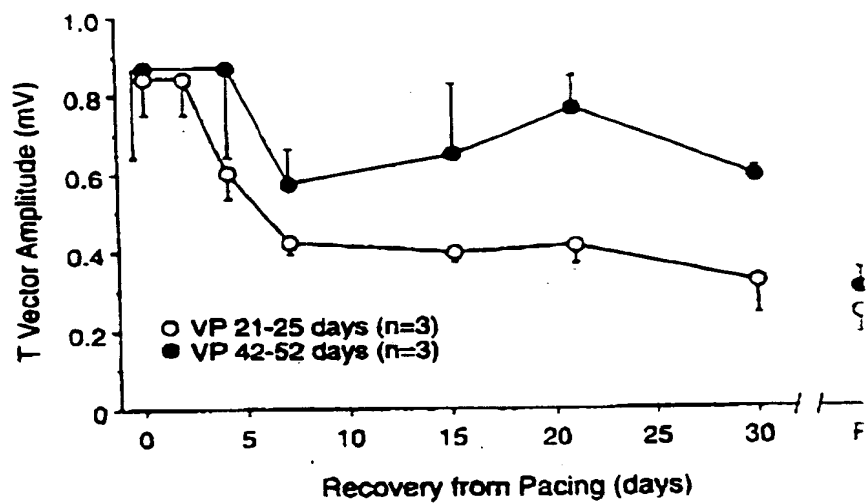

FIGURE 7

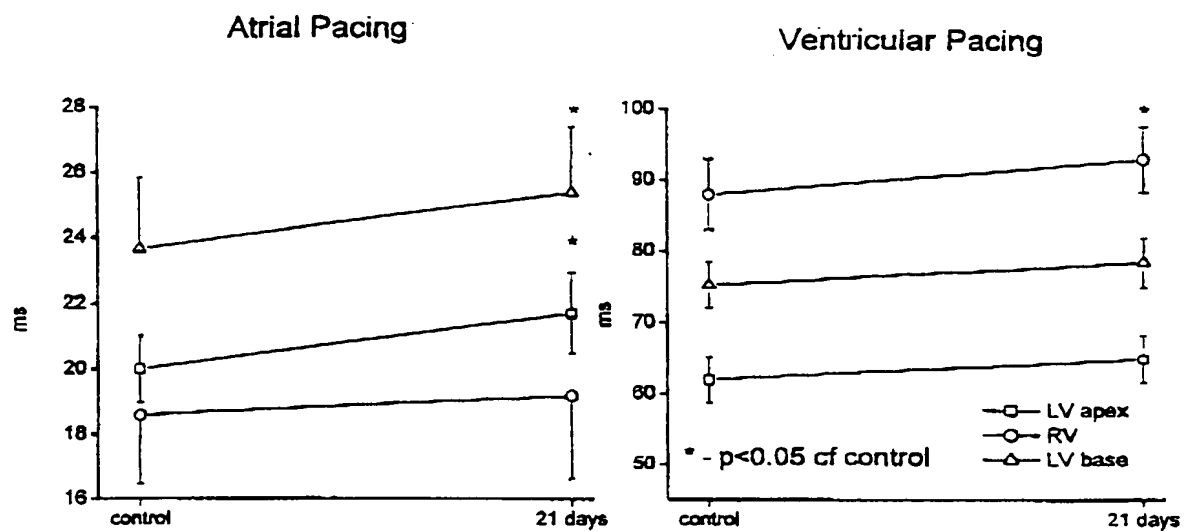

FIGURE 8

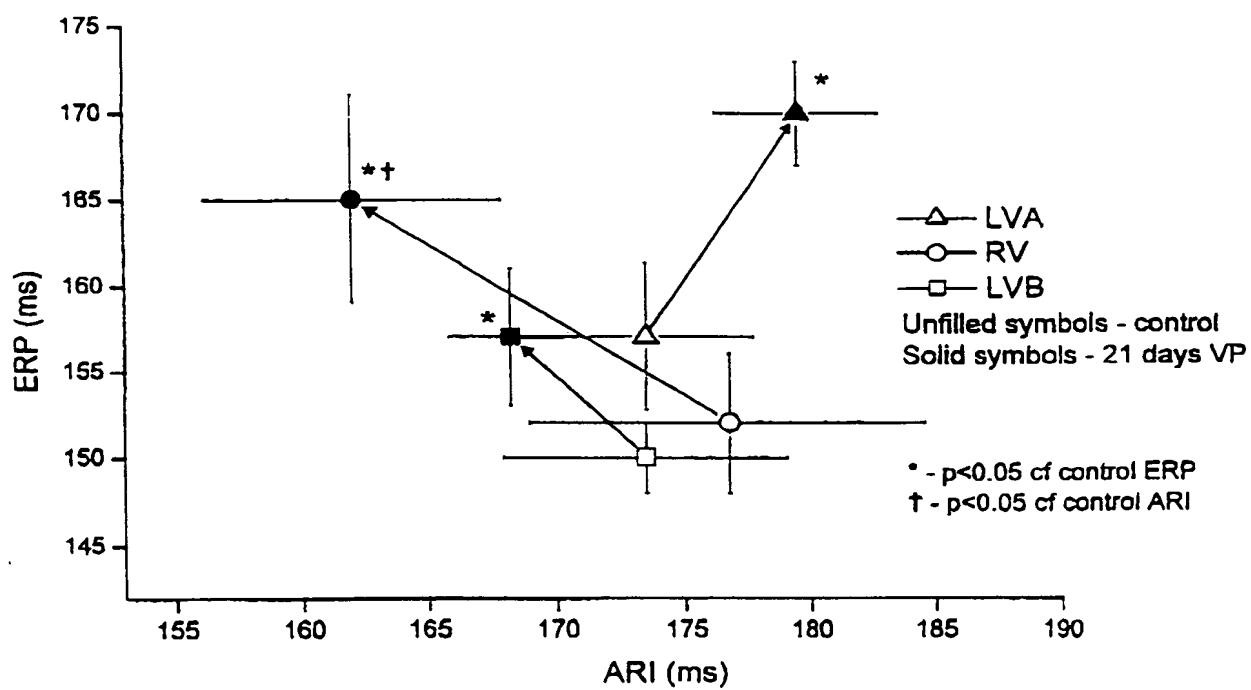

FIGURE 9

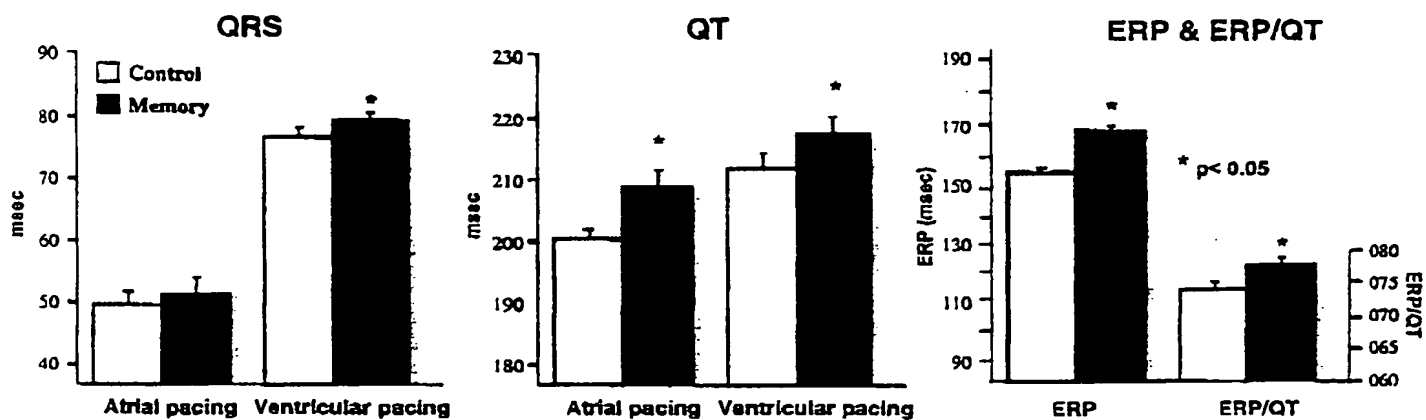

FIGURE 10

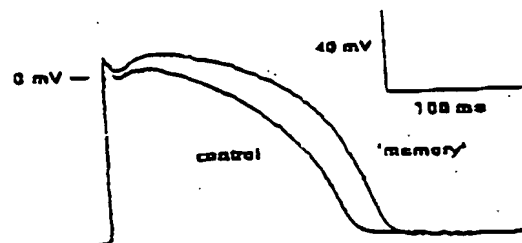

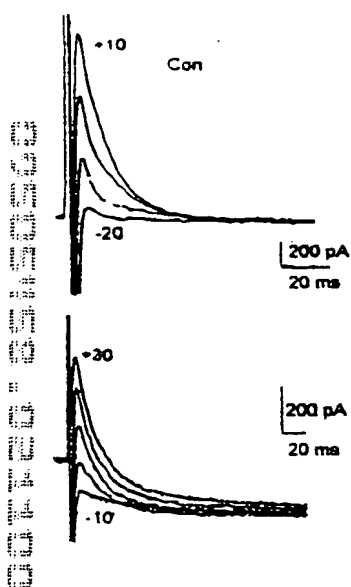

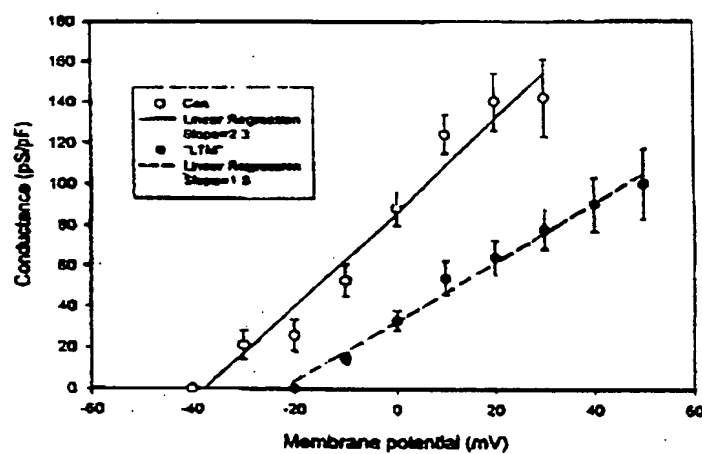

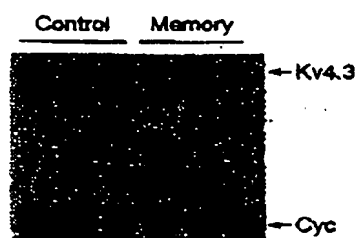

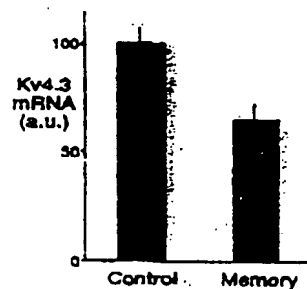

FIGURE 11

		Averaged ERP from all experiments		
Mean	LVB	146	158	8%
	LVA	139	158	12%
	RV	140	152	8%

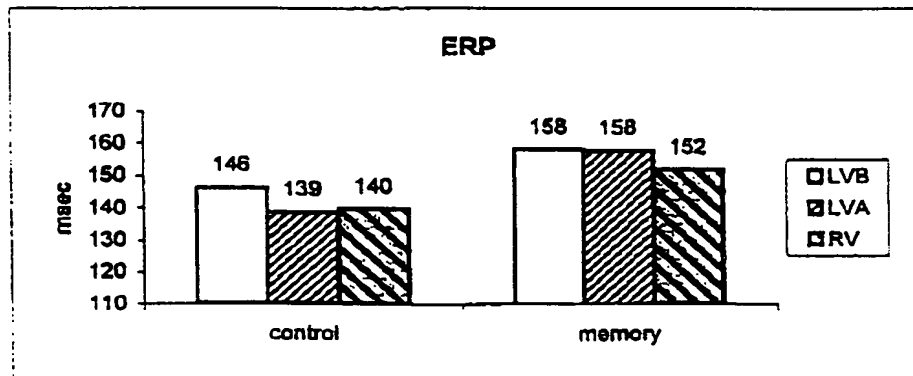

FIGURE 12